

Antegrade enema after TME for LARS

Dr Denost, Pr Zerbib, Pr Rullier

CHU Bordeaux

Colorectal unit

Management of functional disorders With antegrade enema



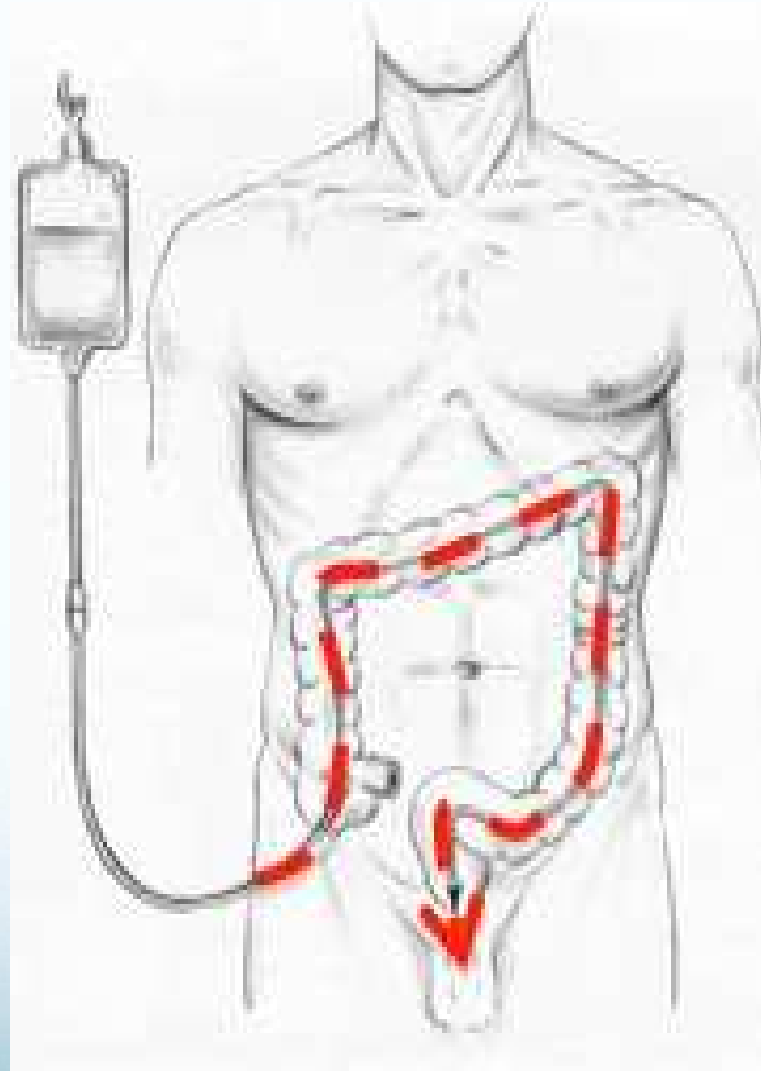

Methods : Percutaneous endoscopic caecostomy



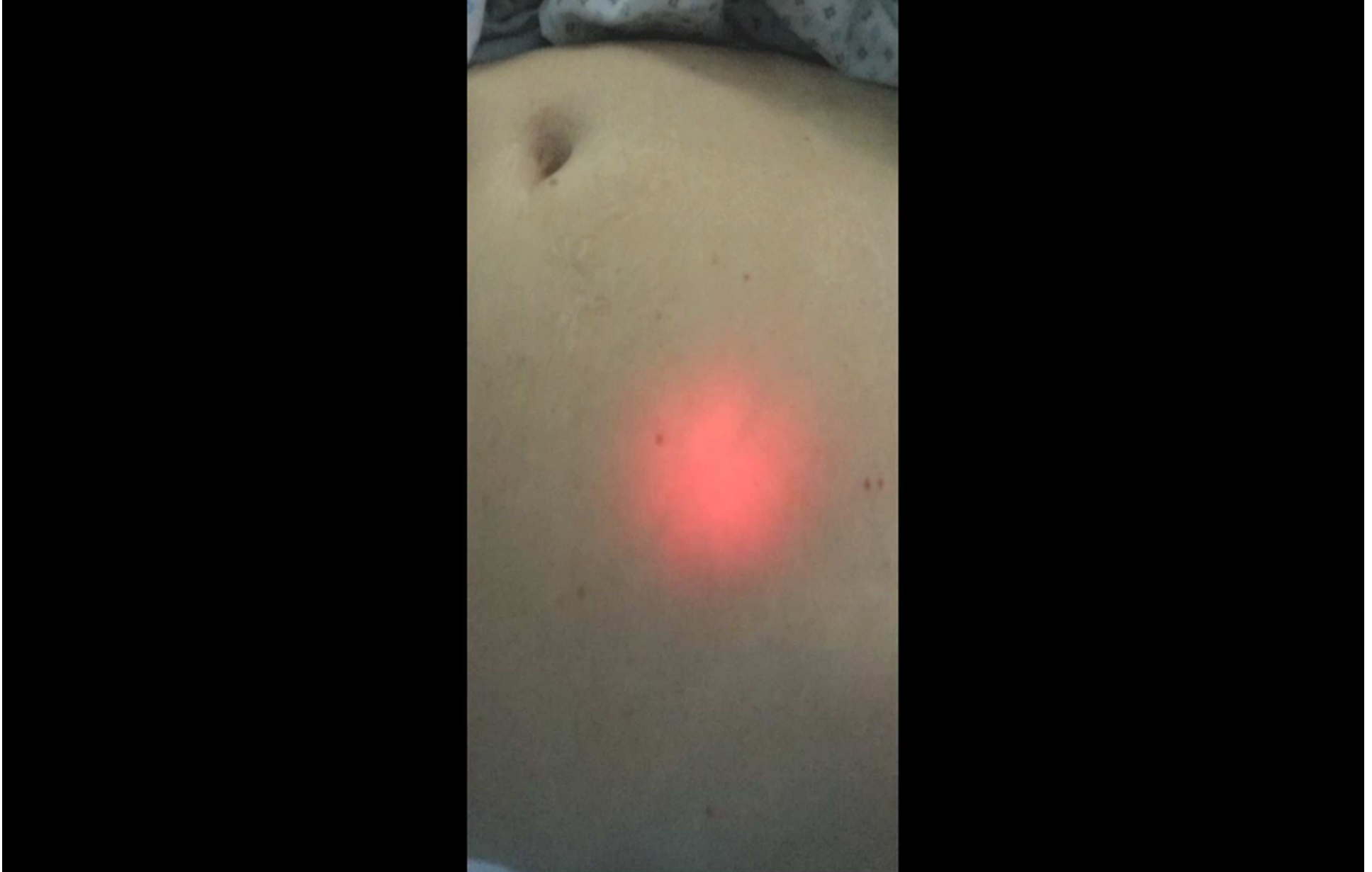

Methods :Antegrade enema



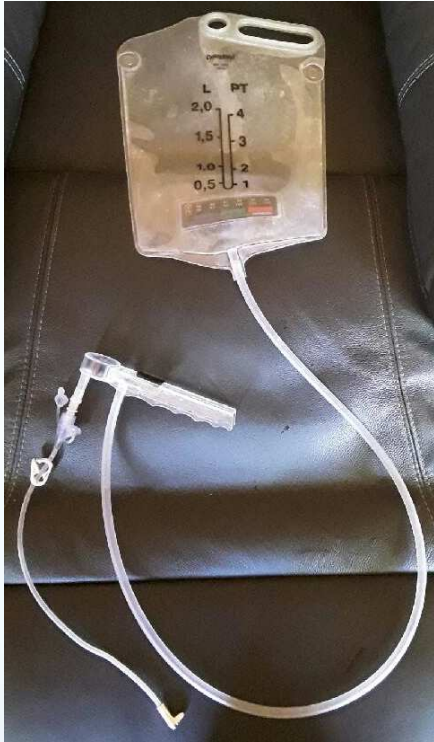

Population study n=27

	n	(%)
Age (years)	62	
Gender		
Male	19	(76)
Female	6	(24)
Surgery		
Low anterior resection	6	(24)
Colo anal anastomosis	18	(72)
Colo perineal anastomosis after APR	1	(4)
Preoperative radio-chemotherapy	22	(88)

Improved LARS score



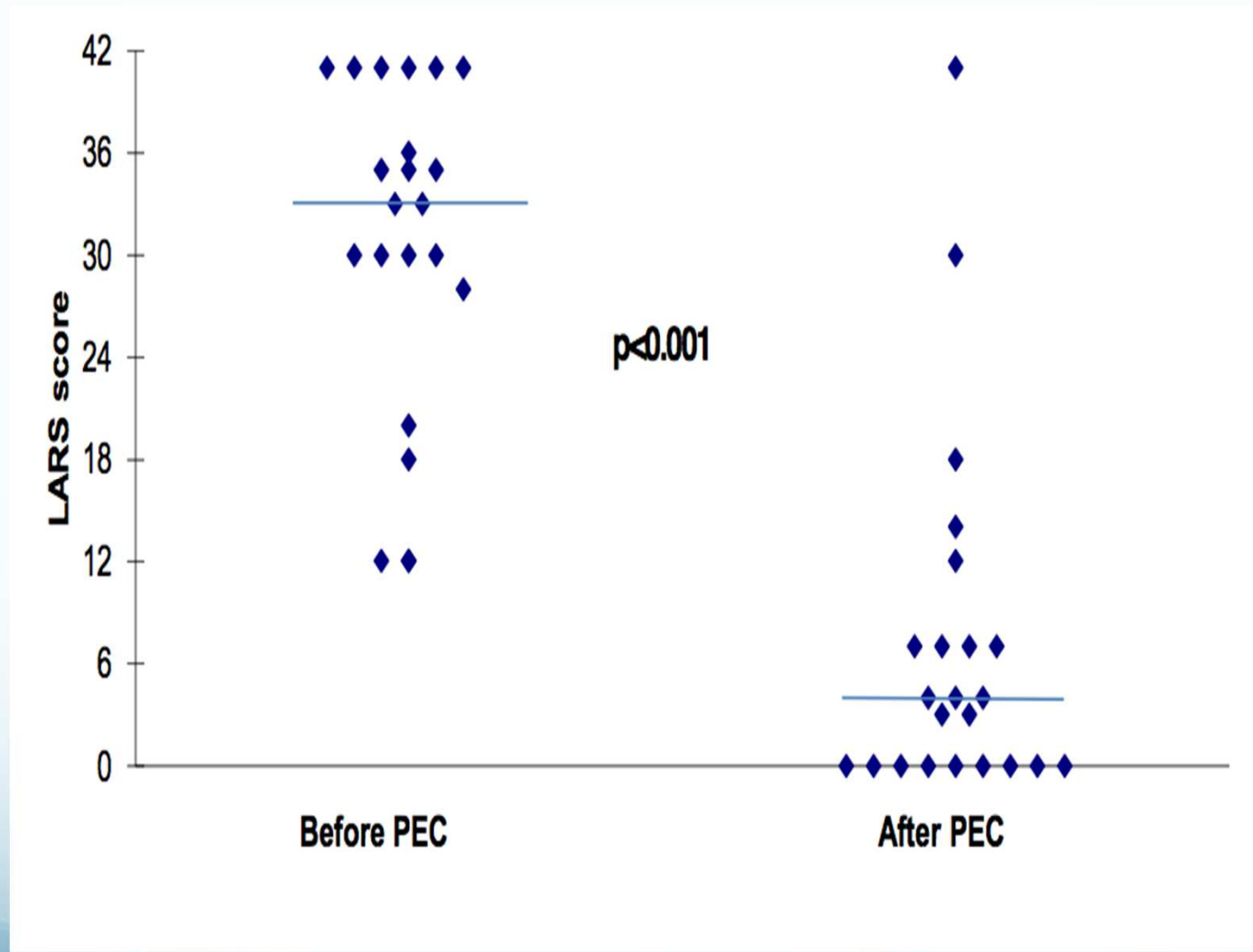

Improved quality of life GIQLI score



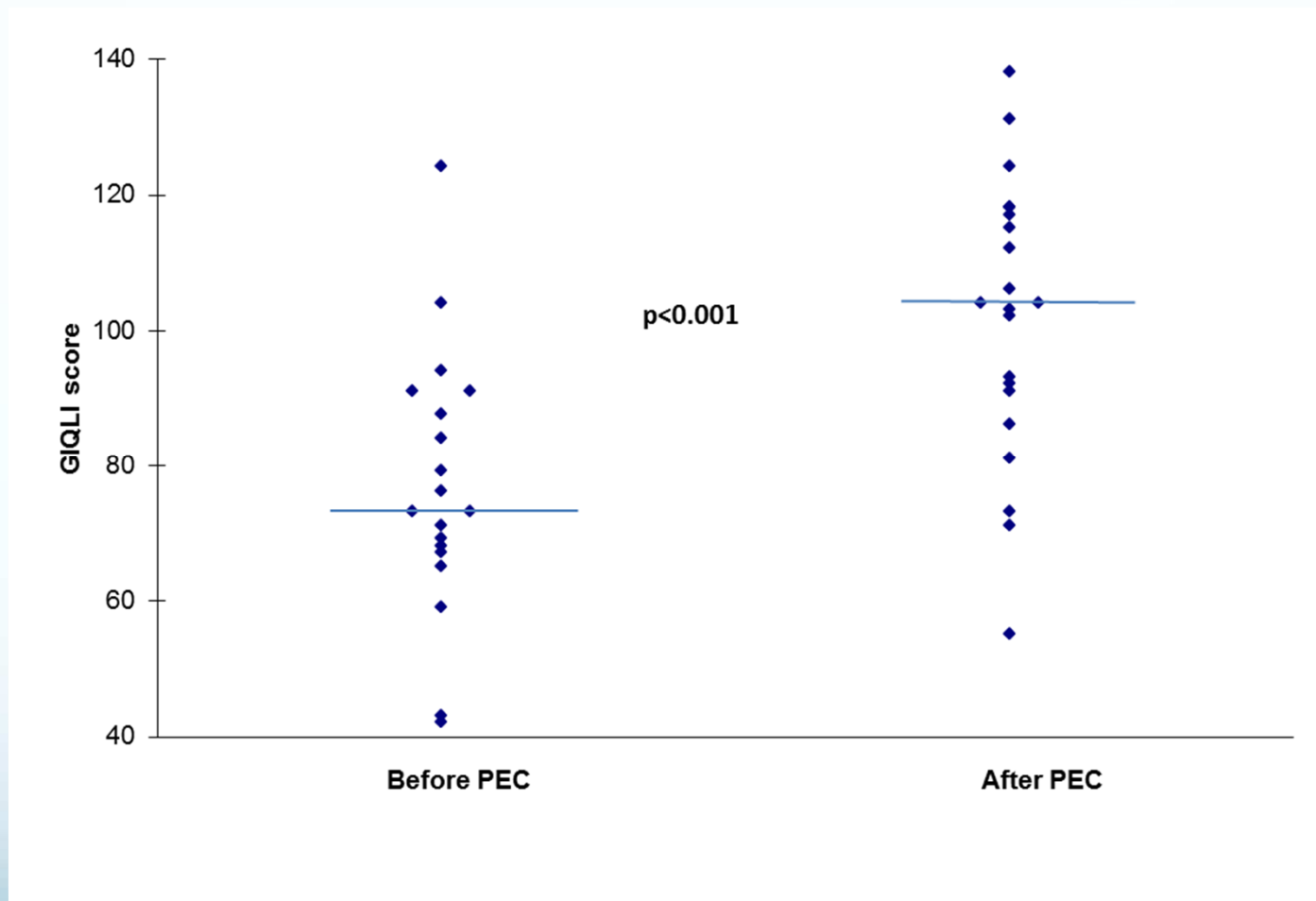

Summary of PEC after TME

- Low morbidity
- 88% success
- Improved continence
- Improved LARS
- Improved QoL